https://www.gjcsro.com/

ScientificScholar [@] Knowledge is power



Review Article

Harmful traditional eye practices in Nigeria and its burden on eye care: A review of literature

Godswill Inye Nathaniel¹, Ugochukwu Anthony Eze²

¹Department of Ophthalmology, University of Port Harcourt Teaching Hospital, Port Harcourt, ²Department of Ophthalmology, Federal Medical Centre, Asaba, Nigeria.

ABSTRACT

Background/Aim: The use of traditional eye medication (TEM) is an age-long practice whose negative effects on eye health have been well documented. TEM involves the application of different harmful preparations to the eye as a form of treatment. This article is aimed at highlighting the burden of harmful traditional practices on eye care in Nigeria.

Methodology: A review of available literature was conducted to summarize the different types of harmful traditional eye practices in Nigeria, including the many different preparations used. Prevalence of harmful traditional practices, determinants, burden in Nigeria. Issues relating to determinants, prevalence, indications for TEM use, presentation of patients with a history of TEM use, ocular complications following TEM use, the pathway to blindness with TEM use, economic burden, and prevention were considered in the review. The prevalence of TEM use was 15.5%, and the common determinants included low socioeconomic status, rural residence, poor access to conventional eye care, and cultural beliefs. The indications for the use of these medications included blurring of vision, red eyes, ocular pain, and itching. Patients who used TEMs presented with various levels of visual impairment (14.5% and 13.1%, respectively, for moderate and severe visual impairment), and 51.3% were reported blind at presentation. The common complications of these agents were corneal scars (opacities), staphylomas, endophthalmitis and panophthalmitis, corneal ulcers and perforations, uveitis, band and bullous keratopathies, complicated cataracts, subluxated lens, and descemetoceles.

Conclusion: The prevalence of TEM use, visual impairment, and blindness arising from it is high in Nigeria. The ocular morbidities that follow TEM use constitute a significant burden (economic and otherwise) on eye care delivery in the country. A multipronged approach by stakeholders is required to mitigate the enablers of TEM practice in Nigeria. Furthermore, where there are complications, prompt referral to an ophthalmologist is advocated as they are well-equipped to provide the most appropriate management.

Keywords: Harmful traditional eye practices, Prevalence determinants, Burden, Nigeria

INTRODUCTION

According to the World Health Organization, traditional medicine (TM) is a combination of knowledge, skills, and practices used for health maintenance as well as in the prevention, diagnosis, treatment, or improvement of physical, mental, or social diseases based on theories, beliefs and past indigenous experience from cultures and handed down through generations in a verbal or written form.^[1] The history of TM dates back to the Stone Age.^[2]

Traditional eye medication (TEM) consists of practices or biologically based therapies, organic or inorganic agents that can be applied through different routes of administration to achieve a desired ocular therapeutic effect.^[3] Traditional eye practices are defined as activities that include the use of TEM, performing sacred rituals and prayers, or ophthalmic self-medication to cure an ocular ailment.^[4] Some of these practices involve the use of or application of substances or mechanical or thermal devices to eye surfaces and adnexa.^[5] Common examples of such substances include seawater, contaminated water, dry gin, extracts of roots, leaves or trees, herbs, vegetables, powdered charcoal, breast milk, human urine and saliva, excreta of cattle and lizards, kerosene, petrol and other hydrocarbons.^[5,6] These substances are either contaminated (due to poor hygiene handling an application) or toxic to tissues (acidic or alkaline in nature). While contamination exposes the ocular tissues to highly infectious organisms, which have devastating

*Corresponding author: Ugochukwu Anthony Eze, Department of Ophthalmology, Federal Medical Centre, Asaba, Nigeria. ugorexeze@gmail.com Received: 15 October 2023; Accepted: 28 October 2023; EPub Ahead of Print: 18 December 2023 Published: 29 May 2024 DOI: 10.25259/GJCSRO_29_2023

This is an open-access article distributed under the terms of the Creative Commons Attribution-Non Commercial-Share Alike 4.0 License, which allows others to remix, transform, and build upon the work non-commercially, as long as the author is credited and the new creations are licensed under the identical terms. ©2024 Published by Scientific Scholar on behalf of Global Journal of Cataract Surgery and Research in Ophthalmology

Global Journal of Cataract Surgery and Research in Ophthalmology • Volume 3 • Issue 1 • January-April 2024 | 34

outcomes, toxic substances can result in corrosion of the affected tissues.

In most developing countries like Nigeria, alternative practice (TEM) is usually the first line of care as against orthodox or conventional care. The main reasons for this trend are affordability, accessibility, lack of awareness of other options, and perception that TEM is natural, which makes it better than conventional treatment, and, as a result, dissatisfaction with natural treatment.^[6,7] Often, the consequences of these practices culminate in avoidable blindness as these conditions could otherwise have been managed easily without complications and ocular morbidities. Conversely, it is important to note that face washing with clean water, which is a traditional practice, is a documented and accepted strategy for the control of trachoma.^[8]

This review aims to highlight the burden of harmful traditional practices on eye care in Nigeria.

METHODS

This was a traditional narrative review. A Google search was conducted using the Medical Subject heading such as prevalence of harmful traditional practices, determinants, burden, Nigeria. Information obtained was summarised as determinants, prevalence, indications for TEM use, presentation of patients with a history of TEM use, ocular complications following TEM use, the pathway to blindness with TEM use, economic burden, and prevention.

DISCUSSION

Epidemiology

Determinants

In general, the factors that encourage TEM use include limited access to orthodox eye care – likely due to maldistribution of health facilities, especially in rural areas; cultural beliefs and practices, especially in the rural areas; economic factors and lack of awareness.^[9,10] In addition, the heightened interest in the practice of TEM may be a possible factor.^[11,12]

A study in Ekiadolor, a semi-urban community in Edo state, showed that over 90% of the study population were aware of 48.7% of patients with eye conditions in the previous year who used TEM against 41.4% who used orthodox medications.^[7] The reasons given by the respondents of this study included affordability (21.8%), being unaware of orthodox medication (16.5%), preference for natural therapy (14.3%), unsatisfactory orthodox treatment (13.5%), and lack of access (9.8%). The same study reported that males were more likely to use TEM in the community (P < 0.001, odds ratio 2.13). Furthermore, low socioeconomic class was a significant determinant of TEM use (P < 0.001).^[7] There was a significant association (P < 0.001) between educational status and the use of TEM, as those without formal education were 34.8 times more likely to use TEM compared to those with tertiary education.^[7]

Prevalence

Over the years, different studies in Nigeria have reported different prevalence rates of TEM use in Nigeria. The prevalence varies from 1.6% to 55% from the different studies^[3,4,11-14], and the average prevalence of TEM use in Nigeria is 15.5% [Table 1].

INDICATIONS FOR USE OF TEM

There are different indications for the use of TEM in Nigeria, and the most common include blurring of vision, red eyes (inflammation), ocular pain, and itching [Figures 1 and 2].^[10,13]

OCULAR PRESENTATIONS FOLLOWING USE OF TEM

The majority of patients who use TEM as first-line treatment usually presented to the hospital with complicated ocular conditions with varying degrees of visual impairment. In Benin City (2010), Ukponmwan and Momoh reported that 86% of such patients were legally blind in the affected eye at presentation. Meanwhile, 5.3%, 1.8%, and 7.1% presented with severe, moderate, and mild visual impairment, respectively.^[11] In Enugu (2009), diminution of vision, itching, and discharge were the most common presenting symptoms following the use of TEM, with about a quarter of eyes blind at presentation.^[3] However, the majority (80.5%) of the patients had discontinued the use of TEM at presentation due to poor response, worsening condition, and peer counsel.^[3] Another report by Nwosu in southeast Nigeria showed that almost 40% of patients who presented late with penetrating eye injuries had used TEM before coming to the hospital.^[15]

From available literature, the proportion of patients with a prior history of TEM use at presentation to hospital with normal vision to mild visual impairment was 21.3%, moderate visual impairment 14.5%, and severe visual impairment 13.1%, while the prevalence of blindness was 51.3% [Table 2].

COMMON OCULAR COMPLICATIONS OF USE OF TEM

Despite the repeated claim of TM practitioners that TEM can treat numerous conditions, available evidence suggests otherwise, as most initial users of TEM within and beyond Nigeria usually present with TEM-related ocular complications.^[16] In a study to determine the incidence and complications of TEM in a Nigerian Teaching hospital, Ukponmwan and Momoh (Benin, 2010) reported that more than 50% of prior TEM users presented with ocular complications of varying frequencies.^[11] These ocular complications included corneal scars (opacities) [Figure 3], staphylomas, endophthalmitis and panophthalmitis [Figure 4], corneal

Table 1: Successive prevalence of TEM use and nature of TEM used in Nigeria.							
Authors, year of publication	Location	Design	Prevalence	Nature of TEM (%)			
publication Eze <i>et al.</i> , 2009. ^[5]	Enugu, southeast Nigeria (Urban)	Comparative cross-sectional	55%	Animal products Human urine–2.7 Human breast milk–1.3 Cod liver oil–0.7 Plant products herbal extract–28.2 Aloe vera product–6.7 Palm vine–1.3 Palm oil–0.7 Bitter kola extract–0.7 Chemical substances Holy water–37.6 Anointed oil/olive oil–8.7 Black stone–2.7 Natural (spring) water–2.0 Powder–1.3 Salt solution–1.3			
Ukponmwan and Momoh, 2010. ^[11]	Benin, south-south Nigeria	Prospective study	1.6%	Forever living product–0.7 Antimony–0.7 Kerosene–0.7 Harcogen rub–0.7 Plant extract–54.9 Concoction–21.2 Breast milk–3.5 Religious item–3.5 Lead antimony–1.8 Urine–1.8			
Nwosu and Obidiozor, 2011. ^[12]	Onitsha, southeast Nigeria (Urban)	Cross-sectional	3.4%	Soot-0.9 Alcohol-0.9 Not known-11.5 Liquid (from leaves/roots)-86.4 Human urine-6.1 Sugar solution-3.0 Powdery substance-3.0			
Ajite and Fadamiro, 2013. ^[13]	Ado Ekiti, southwest Nigeria (Urban)	Retrospective cross-sectional	13.2%	Holy water-1.5 Kerosene-33.3 Cassava water-20.8 Personal urine-14.6 Cow urine-8.3 Breast milk-8.3 Battery water-4.2 Brake fluid-4.2 Traditional Concoction-4.2			
Achigbu and Achigbu 2017. ^[14] Oyediji, <i>et al.</i> , 2019. ^[3]	Owerri, southeast Nigeria (Urban) Mangu, north central Nigeria (rural/sub-urban)	Cross-sectional	15.8%	Onion-2.1 -			
		Cross-sectional	4.3%	Plant product Leaf extract-28.7 Roots-1.9 Dry leaves-6.7 Chemical powder-29.6 Eye pencil-3.7 Salt solution-0.9 Cigarette smoke 0.9			

(Contd...)

Table 1: (Continued).					
Authors, year of publication	Location	Design	Prevalence	Nature of TEM (%)	
				Animal products Human saliva–1.9 Human urine–0.9 Human breast milk–0.9 Cow milk–0.9 Other concoctions–6.5 Unknown–16.7	

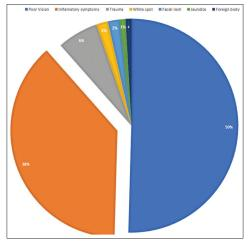

Figure 1: Distribution of the ocular indication for traditional eye medication use in Benin (Ukponwan and Momoh, 2010).

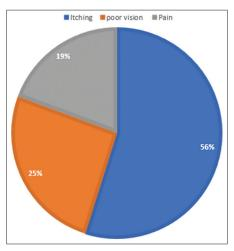

Figure 2: Distribution of the ocular indication for traditional eye medication use at Owerri (Achigbu and Achigbu, 2017).

ulcers and perforations, uveitis, band and bullous keratopathy, complicated cataracts, subluxated lens, and

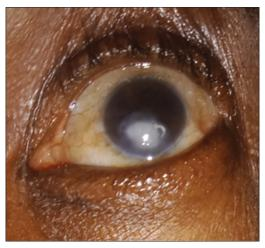

Figure 3: Showing a patient with corneal opacity following traditional eye medication use for presumed measles infection in childhood (courtesy of Dr. U Eze).

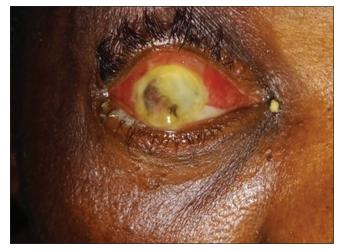

Figure 4: Panophthalmitis in a patient with a history of steroid and traditional eye medication use (courtesy of Dr. U Eze).

descemetoceles. These resulted in either enucleation or evisceration of the affected eye.^[11,15,16]

MECHANISMS/PATHWAY TO BLINDNESS FROM TEM USE

The pathway to blindness from TEM use is complex and depends on the type of material contained in the TEM. [Figure 5] illustrates the multiple pathways to blindness associated with the use of TEM.

Usually, the TEM preparations are not known to follow aseptic protocols, which invariably make the end product potential contaminants for the eye. They also contain chemical agents that can cause allergic reactions or outright injury to the tissues of the eye from the toxicity of a component of the TEM (chemical injury).

Some of the mechanical procedures performed in TEM can cause traumatic injury to structures of the eye. This may also be a portal for the introduction of virulent micro-organisms into the eye from the contaminated instrument. There may also be thermal injury if a hot instrument is used. Structures at risk of this mechanical injury include the lids/lashes, conjunctiva (bulbar or palpebral), and cornea.

Direct chemical injury to these structures may lead to scar tissue formation and cicatrisation in severe cases (especially when not properly managed). This can lead to the shortening of the conjunctival fornices and may culminate in symblepharon or ankyloblepharon formation, ectropion, and/or entropion. Subsequent healing from any assault (chemical injury, allergic reaction, thermal burn, or mechanical injury) can affect the accessory lacrimal glands and mucin-producing cells of the conjunctiva (glands of Moll and Zeis) from the scar tissue formation. This can affect tear production, thus possibly resulting in dry eye syndrome, corneal exposure, and corneal infection. This is more likely

		Proportion (%)
Ukponmwan and Momoh, Benin (2010) ^[11]	 Normal vision-mild visual impairment 	7.1
-	Moderate visual impairment	1.8
	Severe visual impairment	5.3
	• Blindness	85.9
Ajite and Fadamiro (2013) ^[13]	 Normal vision-mild visual impairment 	35.4
	Moderate visual impairment	27.1
	Severe visual impairment	20.8
	• Blindness	16.7

TEM: Traditional eye medication

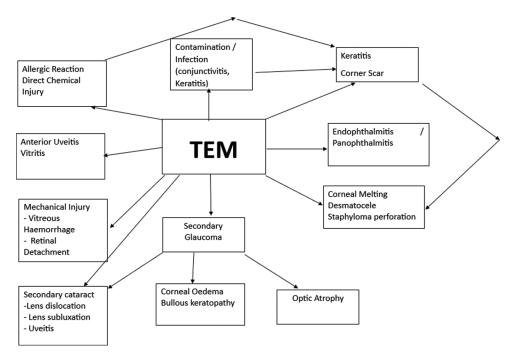

Figure 5: Pathways to blindness with the use of traditional eye medication.

to occur when the protective function of the lids is reduced due to cicatrix formation. This may be further complicated by delay and instillation of the same or another preparation (TEM), which may worsen the existing injury, increase inflammation and infection, and the cycle continues if not interrupted by appropriate medical care.

Chemical injury occurs mainly following exposure to alkaline substances, which are lipophilic in nature, which makes them easily penetrate tissues compared to acids, which usually cause coagulation or precipitation when they come in contact with tissue proteins. Alkali-based chemicals can cause corneal ulcers, corneal melting, and descemetocele formation.

CORNEAL ULCER/ENDOPHTHALMITIS/OR PANOPHTHALMITIS

Application of contaminated preparations to the eye may introduce any possible infection micro-organisms (bacteria or fungi). They can lead to infection of the ocular surface and result in conjunctivitis, corneal ulcer (with or without hypopyon), corneal abscess, anterior uveitis, and even corneal melting and perforation. If treated well at this stage with appropriate antibacterial agent, the globe may be salvaged. When healing occurs, the cornea may end up with varying degrees of corneal scar, which is a function of the layer of the corneal affected by keratitis. Studies have shown that bacterial infections are the most common organisms implicated in keratitis, including coagulase-negative staphylococci (which are common eye commensals), which have been associated in almost 50% of cases.^[17-31] Other bacterial species include Staphylococcus aureus (5-36%); Pseudomonas aeruginosa (5-24%); Streptococci species (7-16%); Enterobacteriaceae (15%); Corynebacterium spp. (14%) and Propionibacterium species (9%).^[18-31] Interestingly, the Nocardia species, which was considered to be rare, was shown by the 'Steroids for Corneal Ulcers Trial' to be the 3rd most common micro-organism implicated in infectious keratitis (11%).^[32,33] Another organism reported to be more frequently implicated is the Moraxella spp.^[34-36] Furthermore, Neisseria (gonorrhoea and meningitis), Haemophilus influenzae, Corynebacterial diphtheriae, and Listeria species are organisms reported to penetrate an intact cornea without initiating tissue injury by keratitis.[37-41] Neiserria gonorrhoeae has been implicated in urine containing TEM and fungi such as Aspergillus, Fusarium, and Candida species.^[17] Infection with N. gonorrhoeae is common with urine-based TEM, while fungi infection is common with plant-based TEM.

If not referred and treated appropriately, endophthalmitis results in infection and inflammation of the vitreous cavity. This can further progress to panophthalmitis with the involvement of all the layers of the eye. There can also be corneal melting, which may lead to descemetocele formation and a potential site for subsequent staphyloma formation due to the weakness of the wall.

Glaucoma

There are many possible pathways to the development of secondary glaucoma, and these include tissue damage from inflammation following mechanical, thermal, or chemical injury and microbial infections and trabeculitis, trabecular scaring, infectious debris, and trabecular injury or damage itself. Furthermore, some TEM contain a steroid mixture, and steroid responders may develop glaucoma in the long term, especially in the absence of infectious complications of TEM. Some lens-related glaucoma (from subluxated lens in the anterior chamber [AC], lens particle glaucoma) can also be seen following instrumentation.

Cataract

Secondary cataracts may develop following mechanical instrumentation. Following couching, the lens could be subluxated into the AC or dislocated into the vitreous. The lens in the AC can cause iritis and vitritis if lens proteins sip into the AC or vitreous chamber. Dislocation of the lens into the vitreous can also lead to retinal detachment. Inflammation in the vitreous can provide a scaffold for the formation of traction bands. Mechanical injuries from couching can also cause vitreous haemorrhage.

ECONOMIC BURDEN

Considering the wide range of TEM and traditional eye practices prevalent in the country (with some possibly still not documented), it will be difficult to estimate the economic burden on a system directly. Furthermore, it may be difficult to directly extrapolate the direct monetary cost of managing TEM-related blindness, the cost of harmful procedures, the indirect cost of care, and productivity losses. However, a look at some characteristics of the people affected will put a possibly high burden of these practices on resources for eye care in Nigeria and beyond.

The previous studies have reported patients who had a prior history of TEM use or care present with varying proportions of irreversible severe visual impairment (5.5-20.8%) and blindness (16.7-85.9%).[11,13] Although it is difficult to estimate the direct cost of medical care, direct non-medical costs, and the productivity losses of this morbidity-laden state, it is obvious that there is a significant economic burden on the patient and their families. The use of TEM in communities where high out-of-pocket health expenditure is prevalent, especially among those in the lower socioeconomic class, is a potential source of catastrophic health expenditure, which can easily tilt a household into extreme poverty.^[42] On the other hand, even if the system provides funding for such, the cost of low vision care and visual rehabilitation may also negatively impact the health budget. Spending as scarce resources may have been utilised in more gratifying health interventions, such as quality cataract surgery for underserved populations or a particular infrastructure that has a far-reaching health impact.

Ukponmwan and Mommoh reported that about 59% of patients who presented with complications of TEM use fell within the productive age group 21–60 years. This can directly or indirectly affect the finances of the affected household, thus tilting such a household into the poverty dragnet' as children may not meet the financial requirement to attend school or may be forced to stay out of school and take care of their parents. Conversely, though the number of blind children may be less compared to adults, the number of blind years such children will have to live (considering their life expectancy) and the implication of visual disability on the psychosocial development of the affected is a significant burden on the system and source of worry to stakeholders. The cost of managing some of these conditions is prohibitive as treatment may involve complex tertiary care, which may either not be readily available, not affordable to the household, or not even covered by insurance, as is the case in Nigeria, where most medical care is not covered by health insurance.

PUBLIC HEALTH APPROACH TO PREVENTION

1. Primary prevention (Primary eye care)-This includes public health interventions that will prevent deleterious effects of traditional harmful eye practices and enablers of these practices such as general health awareness/public enlightenment/health education; good hygiene/hand washing practices; training in health communication skills for eye health workers and interested non-eye care stakeholders such as teachers and religious leaders, incorporating primary eye care into existing primary healthcare programs; engaging community health workers and other case finders, (including training and empowering willing traditional practitioners to act as case finders); strengthening our referral systems and training non-ophthalmologist physicians (this approach may mitigate the challenges of maldistribution of eye health workers); improving access to quality health and eye care especially health financing mechanisms (national health insurance, state health insurance and community health insurance systems and the grassroots); strengthening existing essential, Drug revolving fund systems; immunisation and Nutrition; provision of basic infrastructure by government (this is another pragmatic approach of addressing maldistribution of health workforce) and enforcement of government regulatory activities which include banning of enabling practices and circulation of certain uncertified 'ophthalmic' products.

2. Secondary prevention-proper medical care following early detection of risk factors and confirmed cases to prevent complications from referrals, proper first aid care and rational use of antibiotics and other medications (e.g., steroids), safe surgical practices such as timely cataract, conjunctival, and lid surgeries. This will depend on the cause and is case-specific.

3. Tertiary prevention-involves treatment of complications, complex/specialised surgical interventions (trabeculectomy, vitrectomy, corneal transplant, and ocular plastic surgeries), and destructive surgeries (enucleation and evisceration) where indicated. Others include provision of rehabilitation services such as: low vision services, visual rehabilitation services, vocational services, provision of ocular prosthesis and pshychotherapy.

The use of TEM is an important cause of diverse ocular morbidities, intractable infections, inflammation, scars or scar tissue, cicatrisation, complicated cataracts, and glaucoma. This constitutes a major burden on eye care in Nigeria. A multipronged approach targeted at minimising or eliminating the enablers of the use of harmful TEM in Nigeria is most expedient. Health education at all levels, good hygiene practices, provision of basic amenities, improving funding, access, and affordability of quality eye care are important interventions needed to curb the menace of TEM use in Nigeria. The role of government policy on universal health coverage, regulation of unwholesome practices, and use of harmful agents cannot be overemphasised.

CONCLUSION

In this review, six studies reported various prevalence rates of TEM use in Nigeria, with a high average prevalence of 15.5% (1.6–55%). The main determinants for its use include poor access to orthodox care (location and affordability), maldistribution of eye care workers, and perception of TEM as natural and safe. Harmful TEM use may initially seem cheaper but eventually places a high burden on the individual and their dependents, especially with avoidable blindness, which has the potential to cause extreme poverty. This also places a burden on the health system due to the cost of rehabilitation and management of complications. Mass health education campaigns and strict legislation on use remains the most important tool for curbing the menace of harmful TEM use.

Ethical approval

Not applicable.

Declaration of patient consent

Patient's consent was not required as there are no patients in this study.

Financial support and sponsorship

Nil.

Conflicts of interest

There are no conflicts of interest.

Use of artificial intelligence (AI)-assisted technology for manuscript preparation

The authors confirm that there was no use of artificial intelligence (AI)-assisted technology for assisting in the writing or editing of the manuscript and no images were manipulated using AI.

REFERENCES

- WHO. Traditional, complementary and integrative medicine. Available from: https://www.who.int/health-topics/traditionalcomplementary-and-integrative-medicine [Last accessed on 2023 Aug 05].
- Ozioma EO, Chinwe OA. Herbal medicines in African traditional medicine. In: Herbal medicine. United Kingdom: Intech Open; 2019.
- Oyediji FJ, Ramyil A, Odugbo P, Mpyet C. Traditional eye practices: A facility based study in North central Nigeria. Jos J Med 2019;13:67-75.
- 4. Enima EB. A survey of traditional eye practices: A case study of the central region of Ghana; 2020 (Dissertation).
- Eze BI, Chuka-Okosa CM, Uche JN. Traditional eye medicine use by newly presenting ophthalmic patients to a teaching hospital in South-Eastern Nigeria: Socio-demographic and clinical correlates. BMC Complement Altern Med 2009;9:40.
- Ebeigbe JA. Traditional eye medicine practice in Benin-city, Nigeria. Afr Vis Eye Health 2013;72:167-72.
- Kayoma DH, Ukponmwan CU. Determinants of the use of traditional eye medication in a semi-urban community in Southern Nigeria. J West Afr Coll Surg 2016;6:49-67.
- Ejere HO, Alhassan MB, Rabiu M. Face washing promotion for preventing active trachoma. Cochrane Database Syst Rev 2015;2015:CD003659.
- 9. Ashaye A, Ajuwon AJ, Adeoti C. Perception of blindness and blinding eye conditions in rural communities. J Natl Med Assoc 2006;98:887-93.
- Fafowora OF. Socio-cultural influences on eye health in a rural underserved community of Oyo state. West Afr J Med 1995;14:134-6.
- Ukponmwan CU, Momoh N. Incidence and complications of traditional eye medications in Nigeria in a teaching hospital. Middle East Afr J Ophthalmol 2010;17:315-9.
- 12. Nwosu SN, Obidiozor JU. Incidence and risk factors for traditional eye medicine use among patients at a tertiary eye hospital in Nigeria. Niger J Clin Pract 2011;14:405-7.
- Ajite KO, Fadamiro OC. Prevalence of harmful/traditional medication use in traumatic eye injury. Glob J Health Sci 2013;5:55-9.
- 14. Achigbu EO, Achigbu KI. Traditional eye medicine use among ophthalmic patients attending a secondary health care center in Southeast Nigeria. Port Harcourt Med J 2017;11:79-83.
- 15. Nwosu SN. Destructive ophthalmic surgical procedures in Onitsha, Nigeria. Niger Postgrad Med J 2005;12:53-6.

- 16. Tan SZ, Walkden A, Au L, Fullwood C, Hamilton A, Qamruddin A, *et al.* Twelve-year analysis of microbial keratitis trends at a UK tertiary hospital. Eye (Lond) 2017;31:1229-36.
- 17. Ting DS, Settle C, Morgan SJ, Baylis O, Ghosh S. A 10-year analysis of microbiological profiles of microbial keratitis: The North East England study. Eye (Lond) 2018;32:1416-7.
- Green M, Carnt N, Apel A, Stapleton F. Queensland microbial keratitis database: 2005-2015. Br J Ophthalmol 2019;103:1481-6.
- 19. Kaye R, Kaye A, Sueke H, Neal T, Winstanley C, Horsburgh M, *et al.* Recurrent bacterial keratitis. Invest Ophthalmol Vis Sci 2013;54:4136-9.
- 20. Tavassoli S, Nayar G, Darcy K, Grzeda M, Luck J, Williams OM, *et al.* An 11-year analysis of microbial keratitis in the South West of England using brain-heart infusion broth. Eye (Lond) 2019;33:1619-25.
- Tam AL, Côté E, Saldanha M, Lichtinger A, Slomovic AR. Bacterial keratitis in Toronto: A 16-year review of the microorganisms isolated and the resistance patterns observed. Cornea 2017;36:1528-34.
- 22. Cariello AJ, Passos RM, Yu MC, Hofling-Lima AL. Microbial keratitis at a referral center in Brazil. Int Ophthalmol 2011;31:197-204.
- Hernandez-Camarena JC, Graue-Hernandez EO, Ortiz-Casas M, Ramirez-Miranda A, Navas A, Pedro-Aguilar L, *et al.* Trends in microbiological and antibiotic sensitivity patterns in infectious keratitis: 10-year experience in Mexico city. Cornea 2015;34:778-85.
- 24. Yu MC, Höfling-Lima AL, Furtado GH. Microbiological and epidemiological study of infectious keratitis in children and adolescents. Arq Bras Oftalmol 2016;79:289-93.
- 25. Kaliamurthy J, Kalavathy CM, Parmar P, Nelson Jesudasan CA, Thomas PA. Spectrum of bacterial keratitis at a tertiary eye care centre in India. Biomed Res Int 2013;2013:181564.
- 26. Zhang Y, Wang ZQ, Sun XG. Etiological analysis and *in vitro* drug sensitivity of bacterial keratitis in northern China in the period of 2006-2015. Zhonghua Yan Ke Za Zhi 2017;53:662-7.
- 27. Acharya M, Farooqui JH, Singh A, Gandhi A, Mathur U. Bacterial isolates in microbial keratitis: Three-year trend analysis from North India. Indian J Ophthalmol 2019;67:1508-9.
- Lin L, Duan F, Yang Y, Lou B, Liang L, Lin X. Nine-year analysis of isolated pathogens and antibiotic susceptibilities of microbial keratitis from a large referral eye center in Southern China. Infect Drug Resist 2019;12:1295-302.
- 29. Politis M, Wajnsztajn D, Rosin B, Block C, Solomon A. Trends of bacterial keratitis culture isolates in Jerusalem; a 13-years analysis. PLoS One 2016;11:e0165223.
- Cabrera-Aguas M, Khoo P, George CR, Lahra MM, Watson SL. Antimicrobial resistance trends in bacterial keratitis over 5 years in Sydney, Australia. Clin Exp Ophthalmol 2019;48:183-91.
- Srinivasan M, Mascarenhas J, Rajaraman R, Ravindran M, Lalitha P, Glidden DV, *et al.* The steroids for corneal ulcers trial: Study design and baseline characteristics. Arch Ophthalmol 2012;130:151-7.
- 32. Lalitha P, Srinivasan M, Rajaraman R, Ravindran M, Mascarenhas J, Priya JL, *et al.* Nocardia keratitis: Clinical course and effect of corticosteroids. Am J Ophthalmol 2012;154:934-9.e1.
- 33. Ting DS, Ho CS, Cairns J, Elsahn A, Al-Aqaba M, Boswell T,

et al. 12-year analysis of incidence, microbiological profiles and *in vitro* antimicrobial susceptibility of infectious keratitis: The Nottingham Infectious Keratitis study. Br J Ophthalmol 2020;105:328-33.

- Peng MY, Cevallos V, McLeod SD, Lietman TM, Rose-Nussbaumer J. Bacterial keratitis: Isolated organisms and antibiotic resistance patterns in San Francisco. Cornea 2018;37:84-7.
- 35. Ting DS, Ho CS, Deshmukh R, Said DG, Dua HS. Infectious keratitis: An update on epidemiology, causative microorganisms, risk factors, and antimicrobial resistance. Eye 2021;35:1084-101.
- Singh P, Gupta A, Tripathy K. Keratitis. In: StatPearls. Treasure Island, FL: StatPearls Publishing; 2023. Available from: https:// www.ncbi.nlm.nih.gov/books/NBK559014 [Last accessed on 2023 Feb 22].
- 37. Tjia KF, van Putten JP, Pels E, Zanen HC. The interaction between *Neisseria gonorrhoeae* and the human cornea in organ culture. An electron microscopic study. Graefes Arch Clin Exp Ophthalmol 1988;226:341-5.
- Pakzad-Vaezi K, Levasseur SD, Schendel S, Mark S, Mathias R, Roscoe D, *et al.* The corneal ulcer one-touch study:

A simplified microbiological specimen collection method. Am J Ophthalmol 2015;159:37-43.e1.

- Synder RW, Hyndiuk RA. Mechanisms of bacterial invasion of the cornea. In: Tasman W, Jaeger EA, editors. Duane's foundations of clinical ophthalmology. Philadelphia, PA: J. B. Lippincott and Co.; 1990. p. 11-44.
- Badenoch PR, Aggarwal RK, Coster DJ. Clostridium perfringens keratitis after penetrating keratoplasty. Aust N Z J Ophthalmol 1995;23:245-6.
- 41. Bartolomei A, Feldman BH, Kozak A, Bunya VY, Woodward MA, Nallasamy N, *et al.* Bacteria keratitis; 2023. Available from: https://eyewiki.aao.org/bacterial_keratitis [Last assessed on 2023 Sep 28].
- 42. Bello SU, Eze UA, Umar MM, Abdull M, Babalola OE. Economic burden of glaucoma in Nigeria: Estimating the direct health care cost in a tertiary eye clinic. Niger J Ophthalmol 2023;31:25-31.

How to cite this article: Nathaniel GI, Eze UA. Harmful traditional eye practices in Nigeria and its burden on eye care: A review of literature. Glob J Cataract Surg Res Ophthalmol. 2024;3:34-42. doi: 10.25259/GJCSRO_29_2023